Case review

CASE REVIEW

SEAL Thoracic Stent Graft



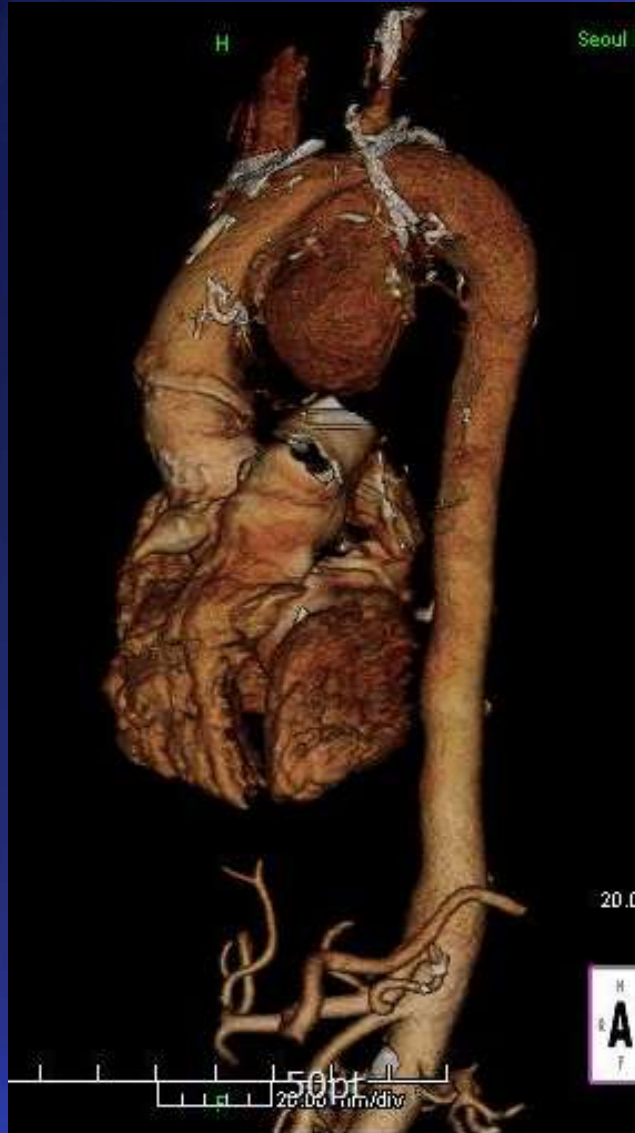

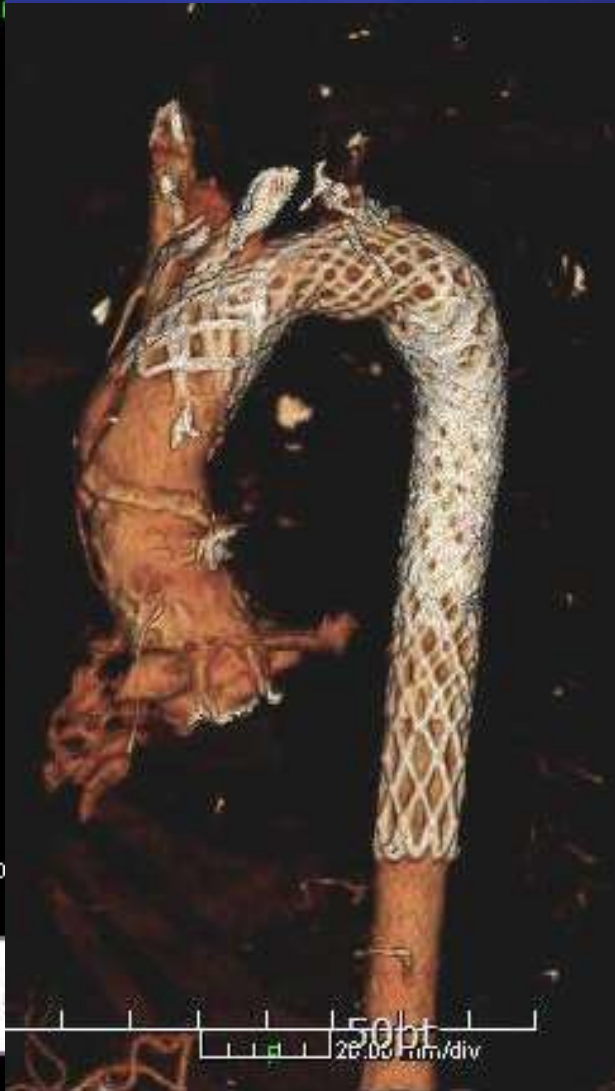

CASE REVIEW

SEAL Thoracic Stent Graft

5 Years F/U



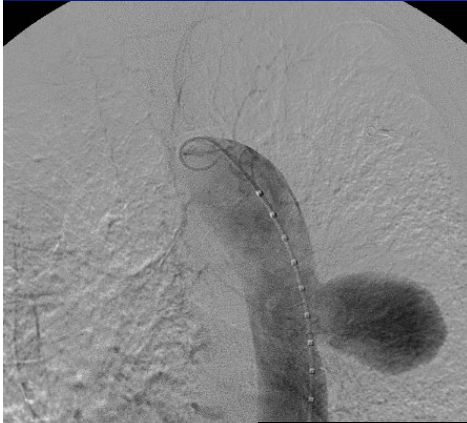

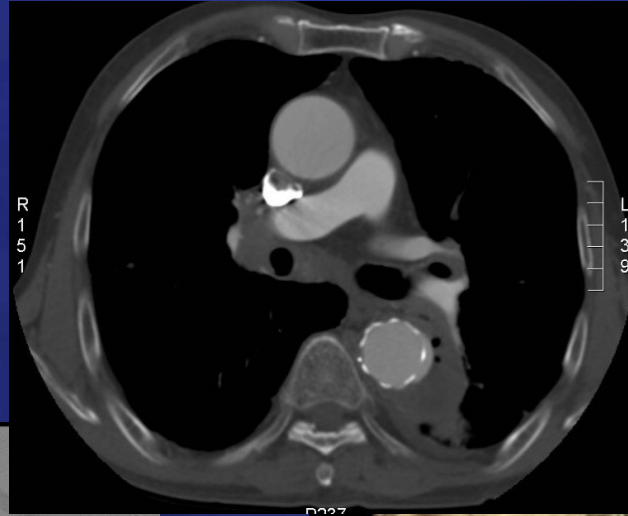

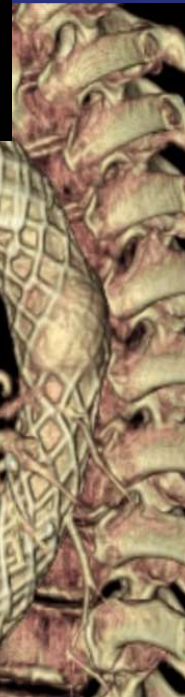

CASE REVIEW

SEAL Thoracic Stent Graft

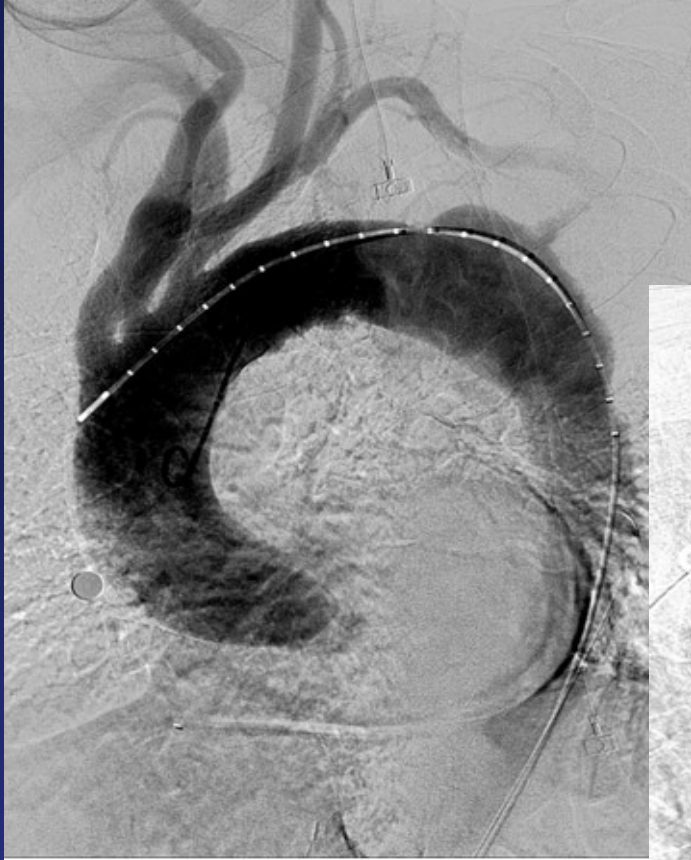

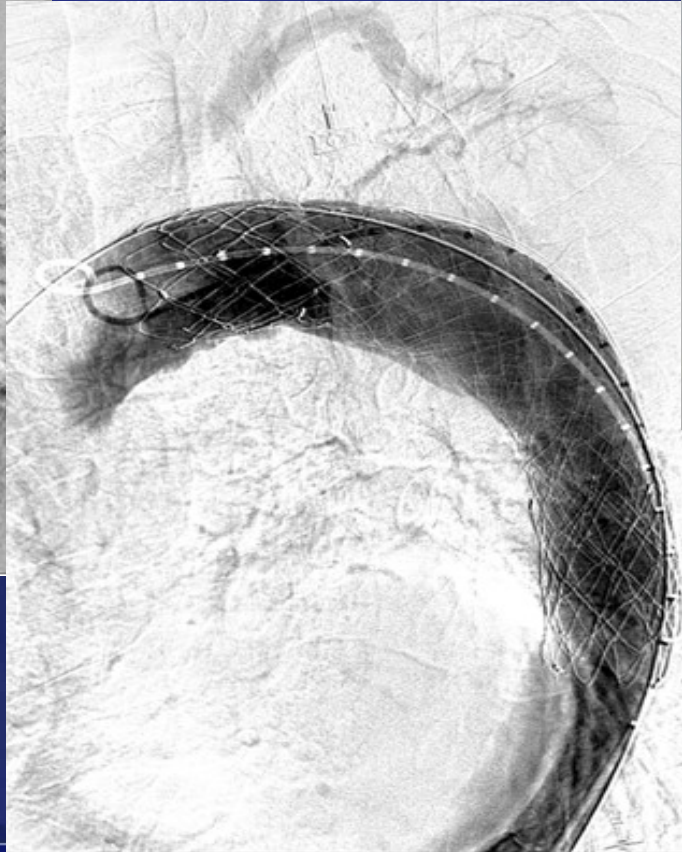

CASE REVIEW

SEAL Thoracic Stent Graft



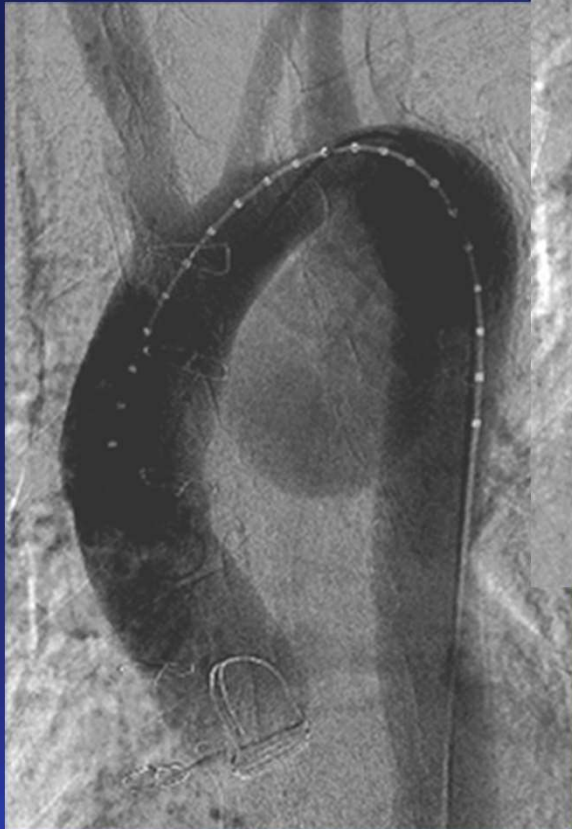

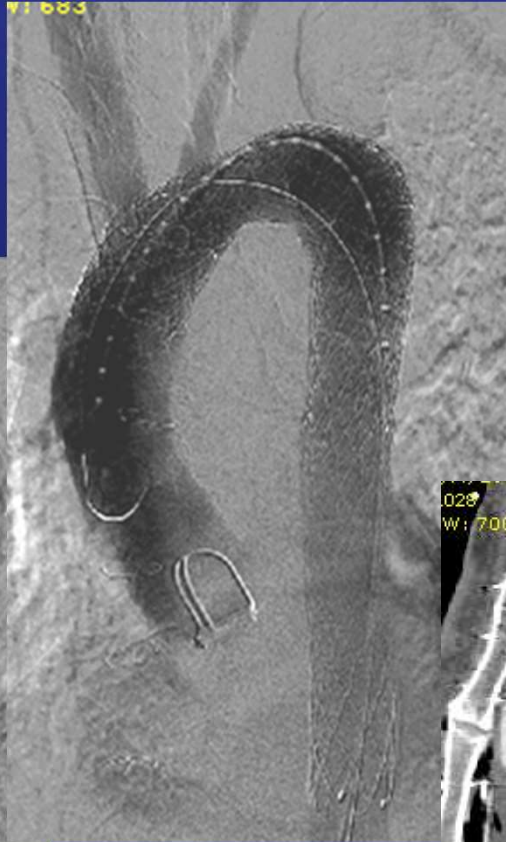

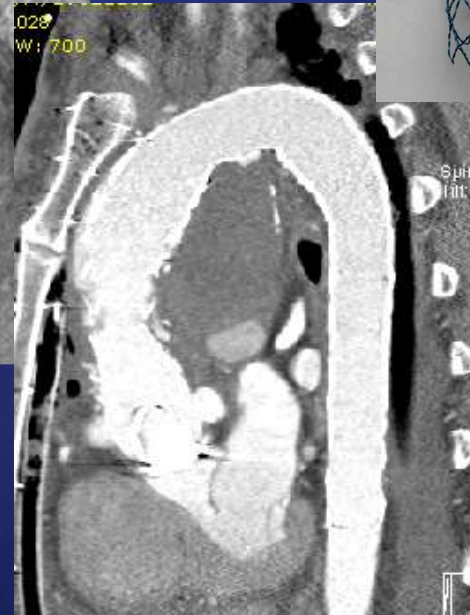

Clinical Experience **Dynamic Occlusion**



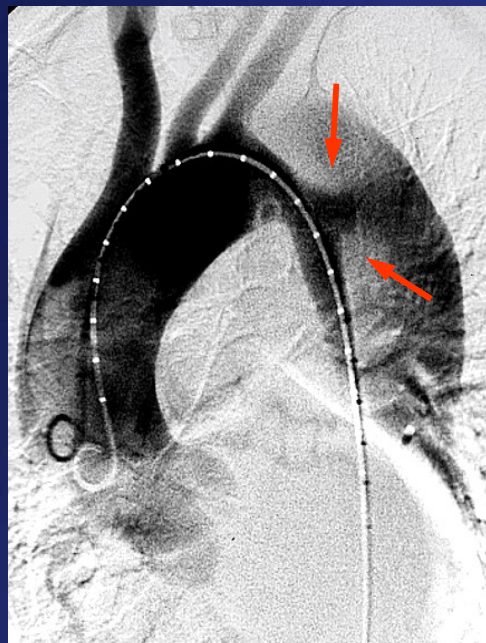

Pre



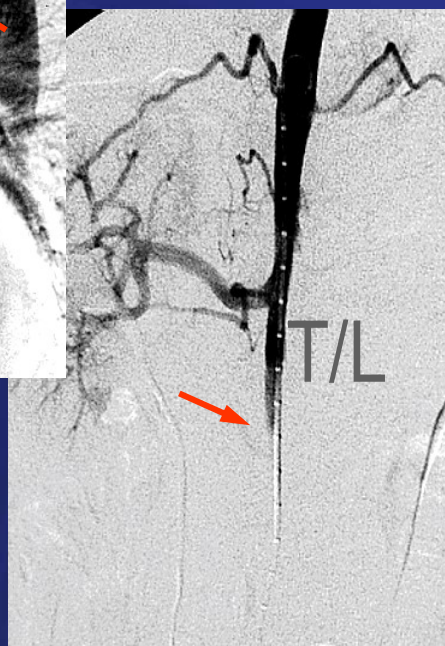

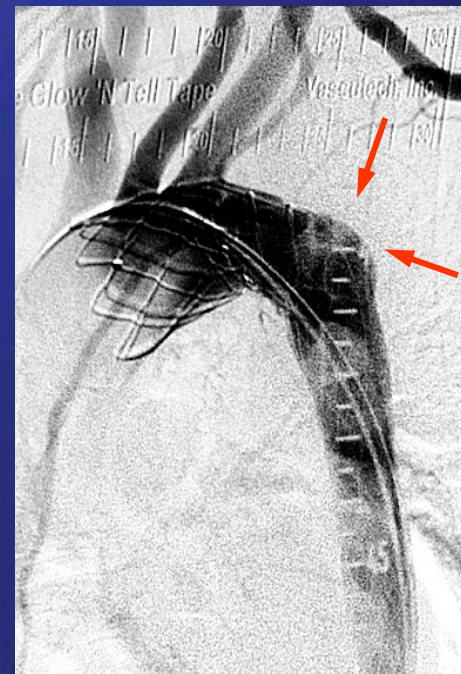

Post



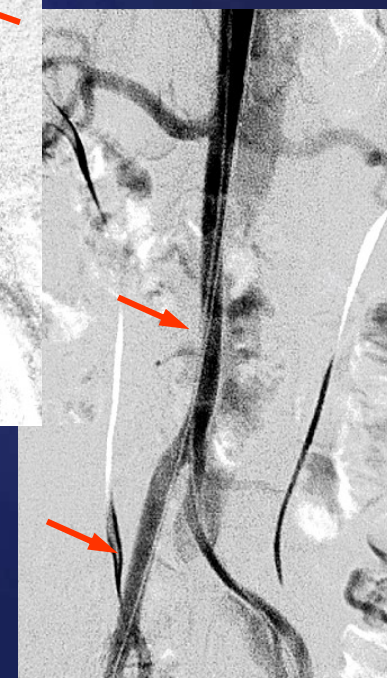

Pressure gradient : 55 (28) $\rightarrow$ 3 (1) mmHg

CASE REVIEW

SEAL Thoracic Stent Graft



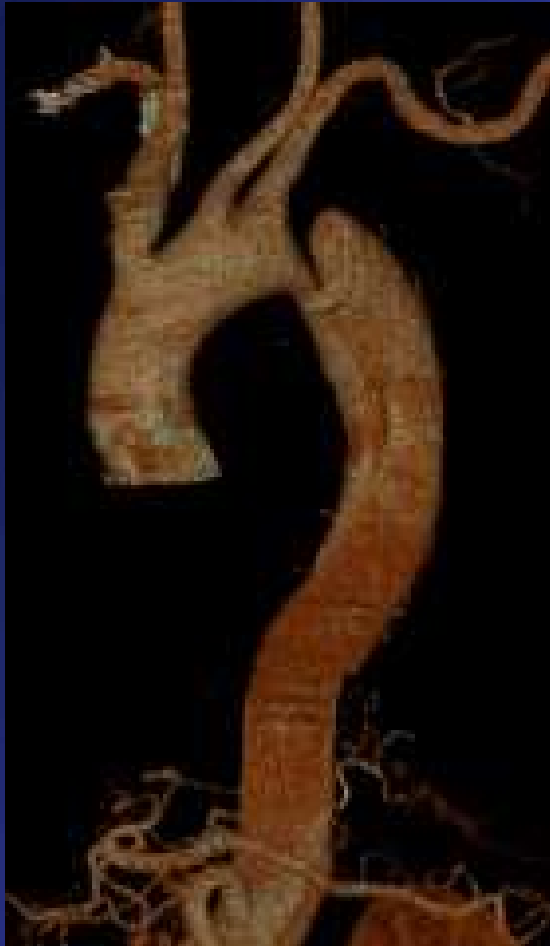

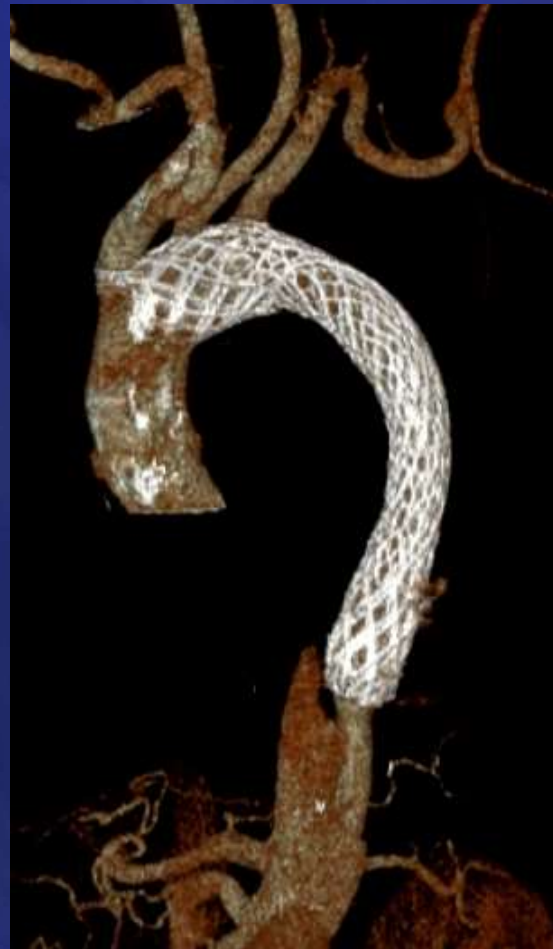

2 Years F/U

CASE REVIEW

SEAL Thoracic Stent Graft



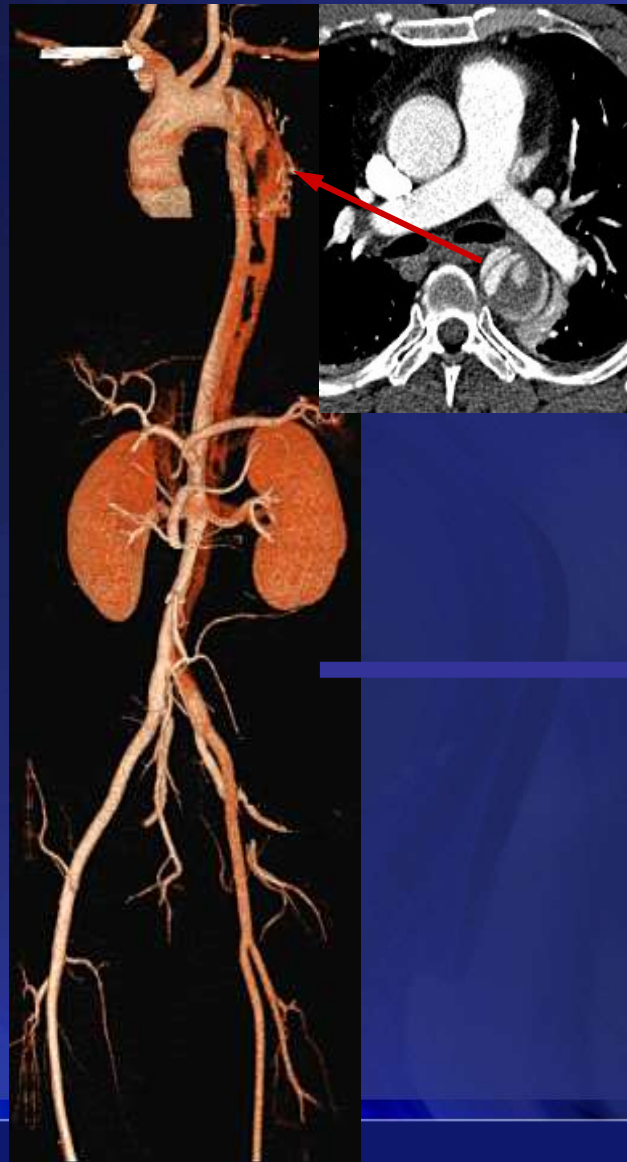

1 year F/U



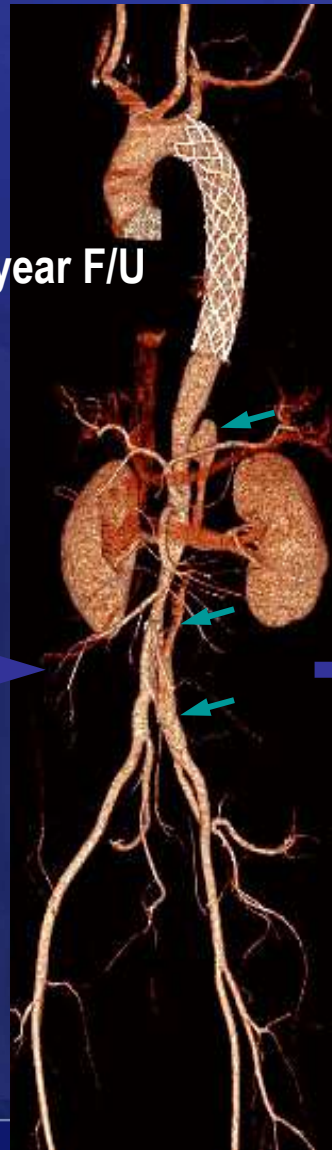

2 years F/U



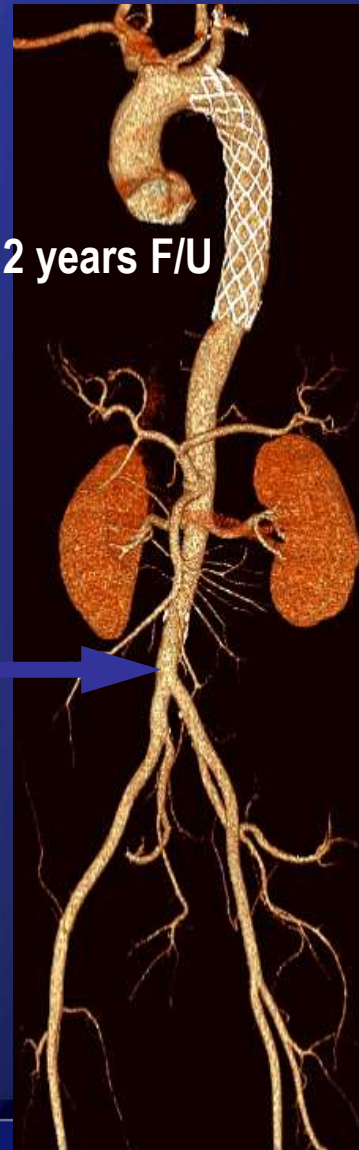

CASE REVIEW

SEAL Thoracic Stent Graft

4 Years F/U



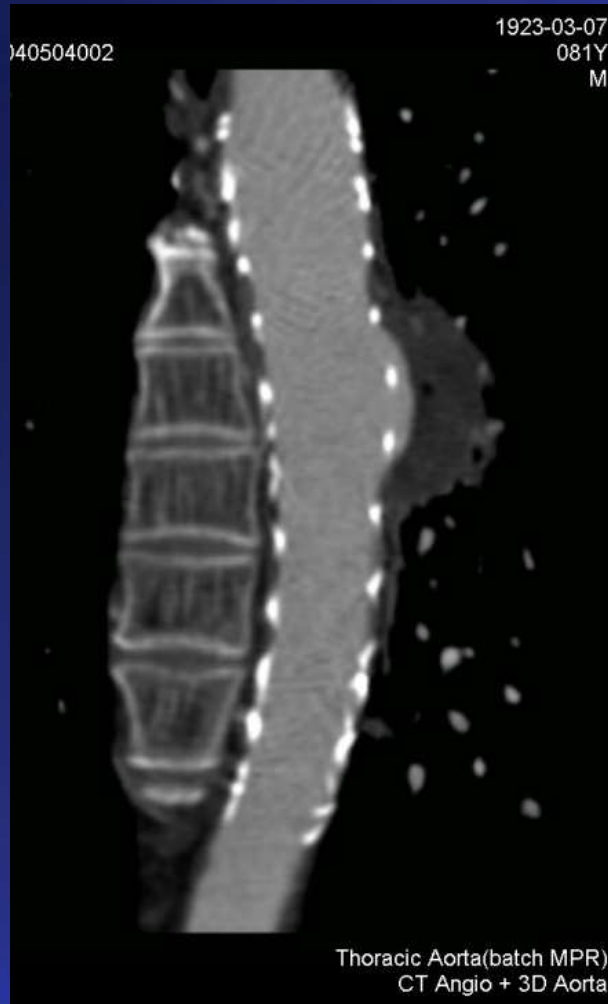

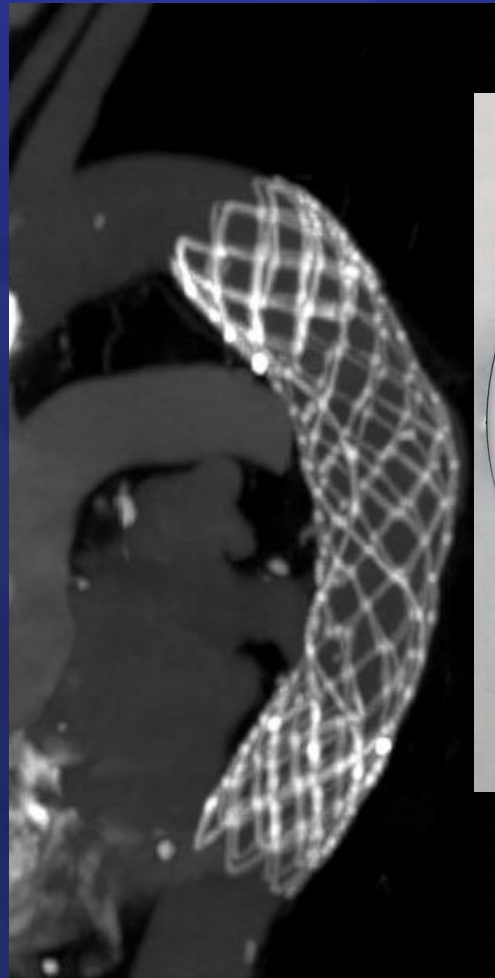

CASE REVIEW

SEAL Thoracic Stent Graft



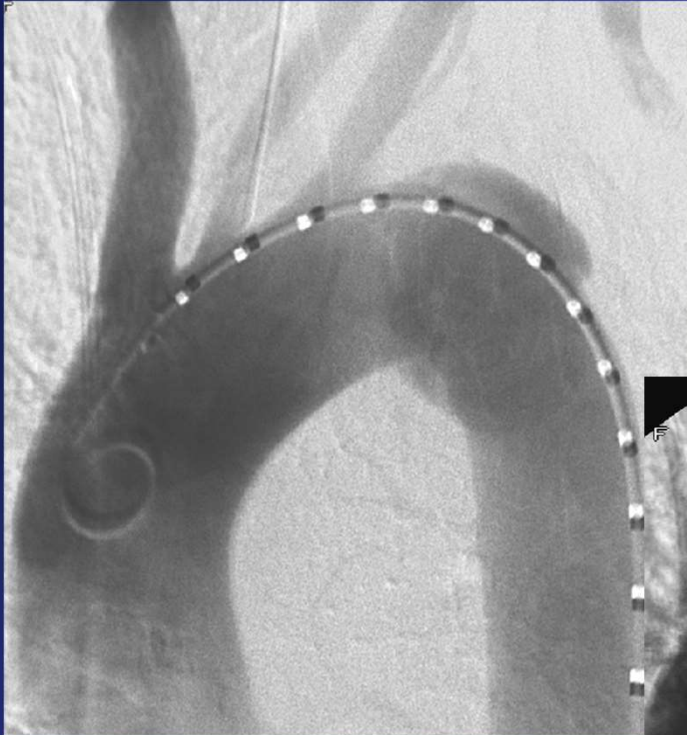

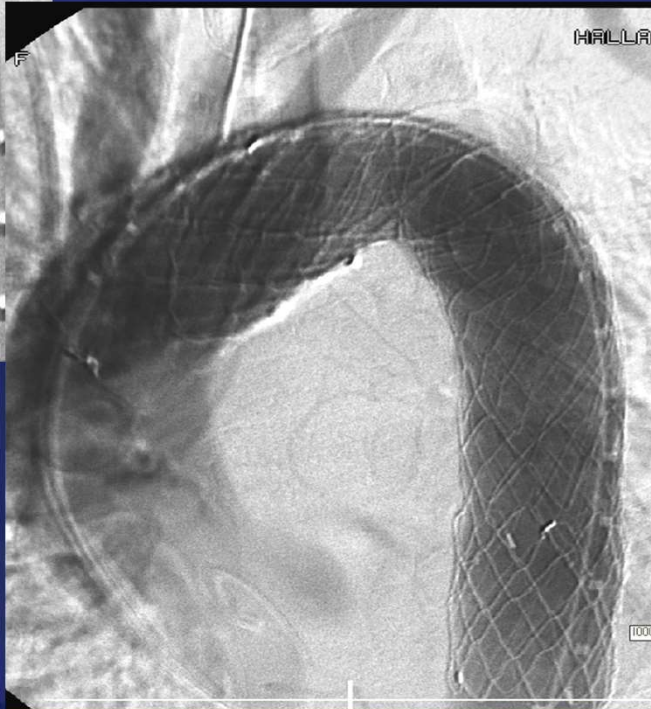

CASE REVIEW

SEAL Thoracic Flex



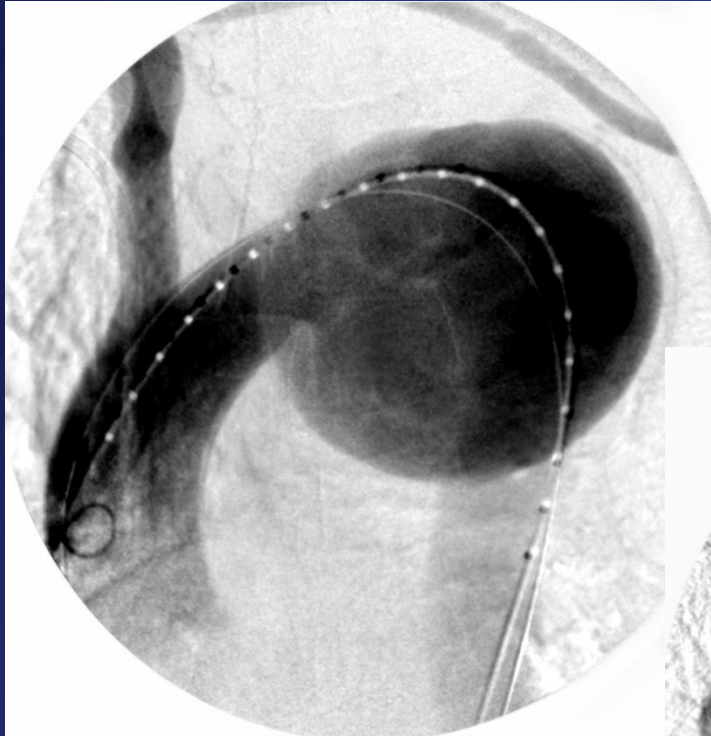

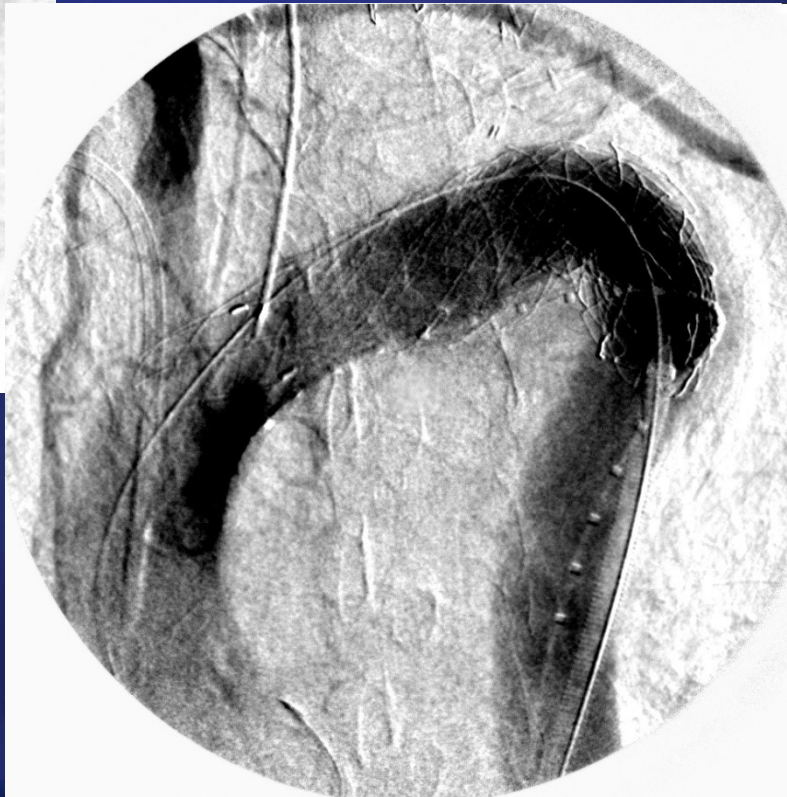

CASE REVIEW

SEAL Thoracic Flex

1 Years F/U



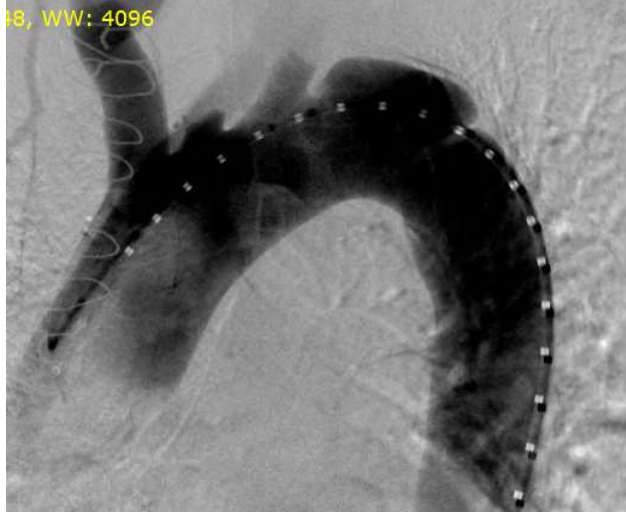

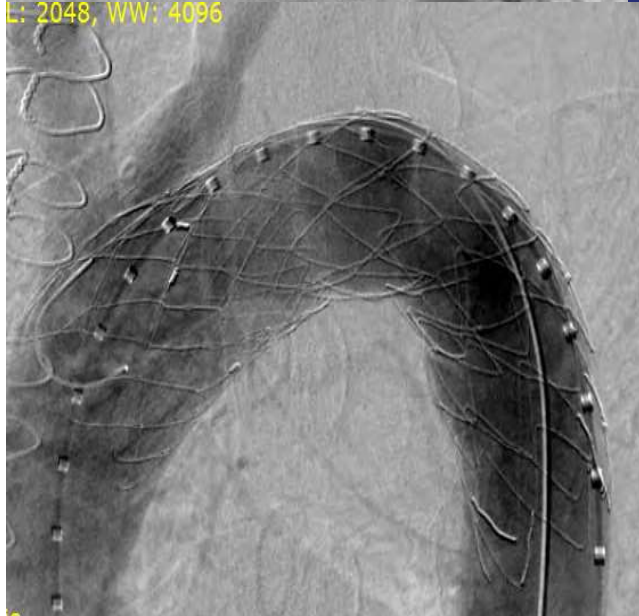

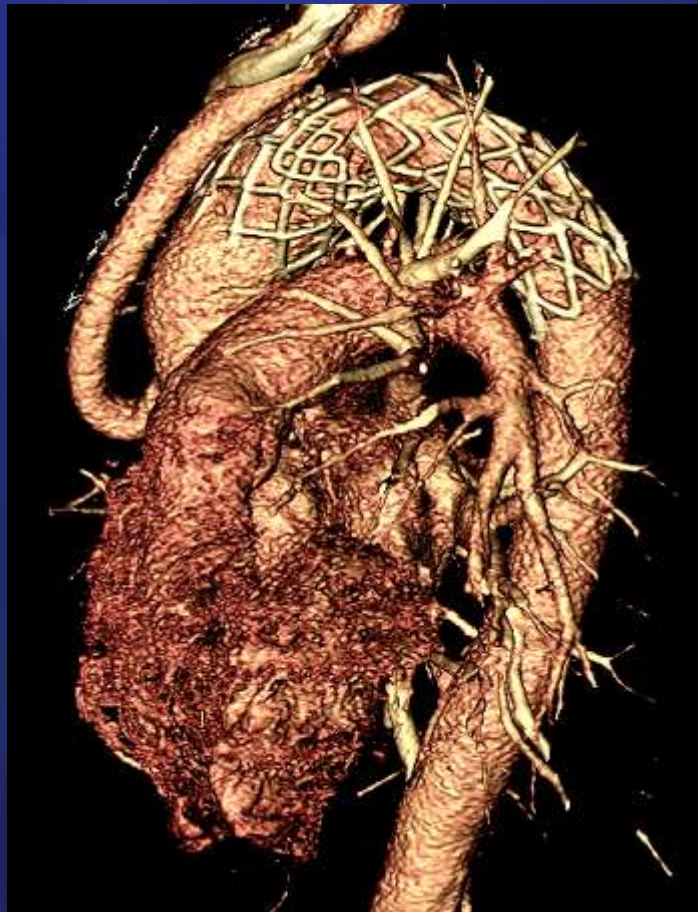

CASE REVIEW

SEAL Thoracic Flex



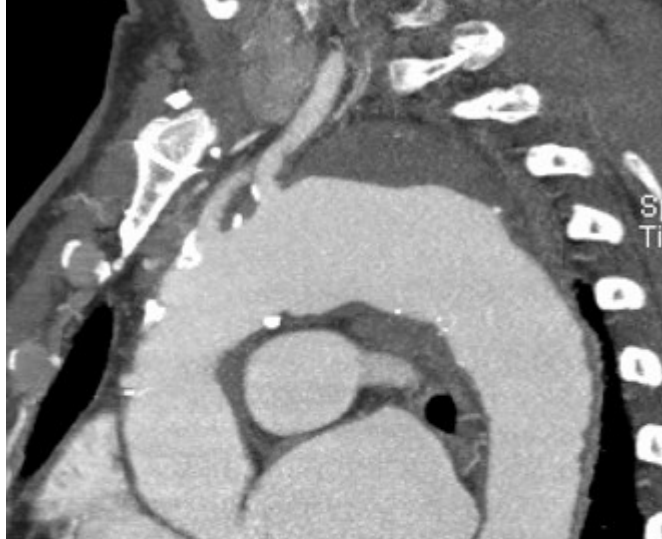

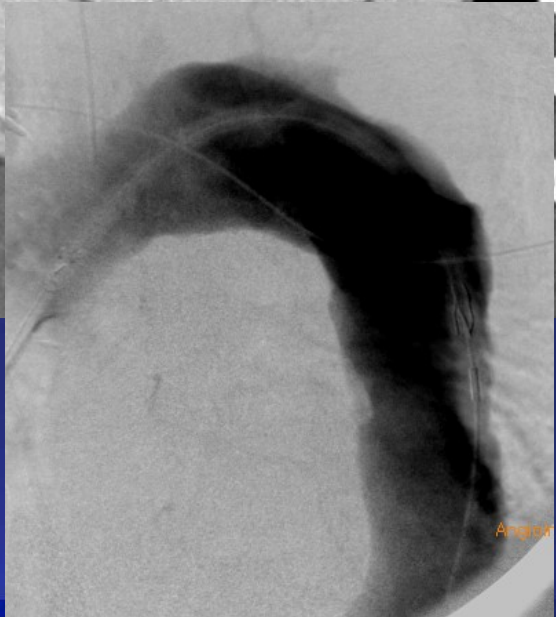

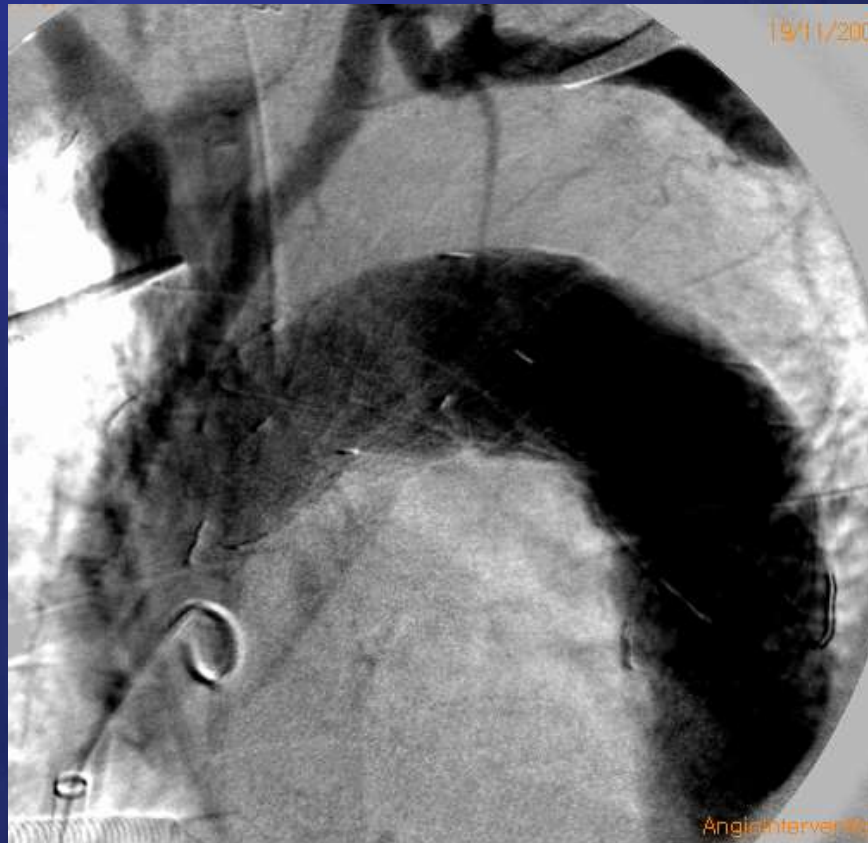

CASE REVIEW

SEAL Thoracic Flex



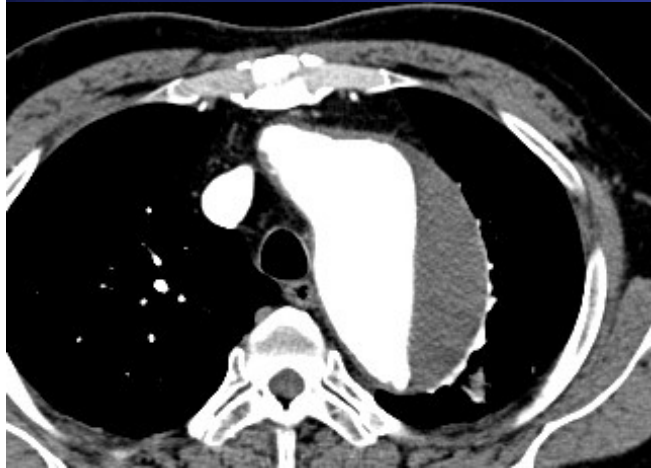

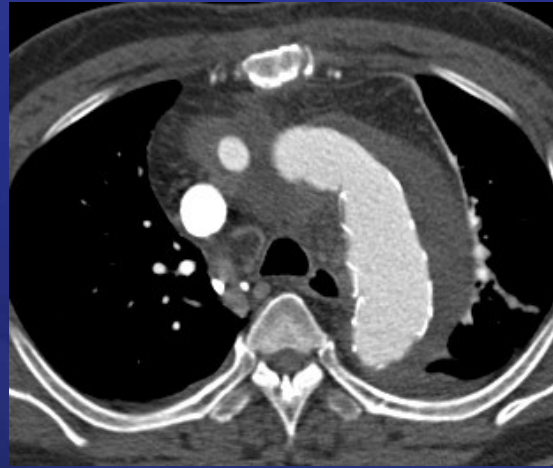

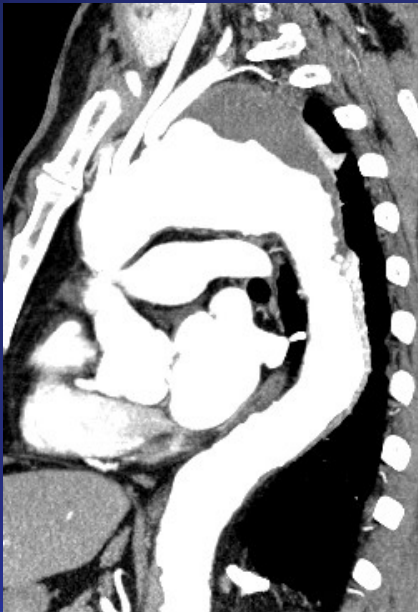

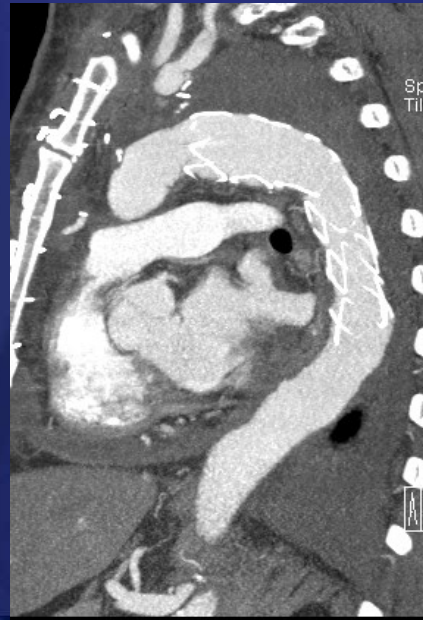

CASE REVIEW

SEAL Thoracic Flex



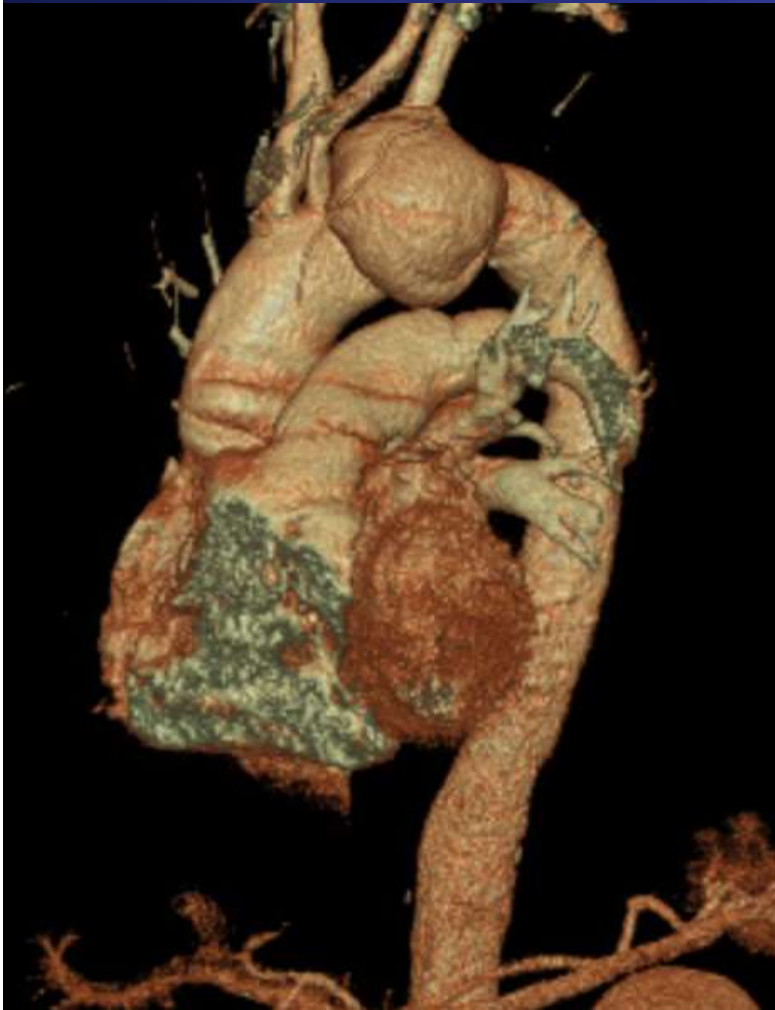

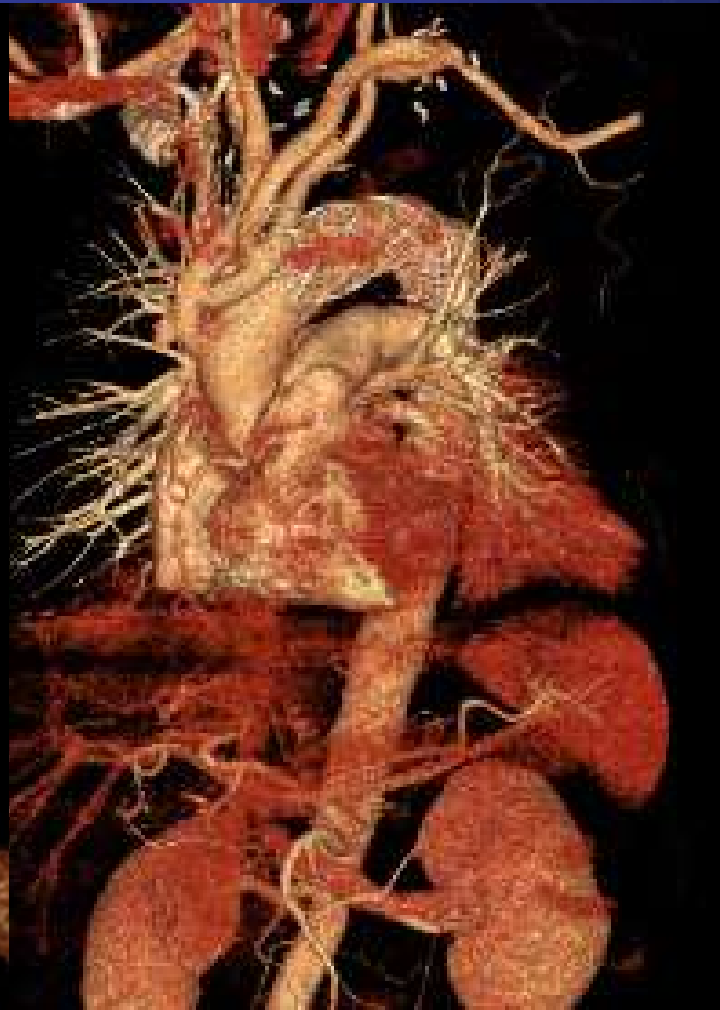

CASE REVIEW

SEAL Thoracic Flex

F/U



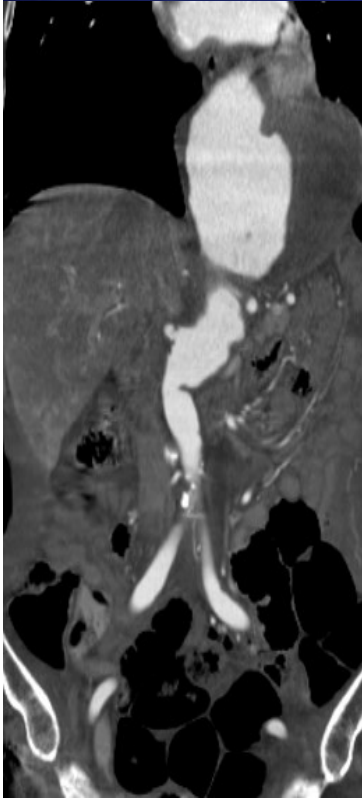

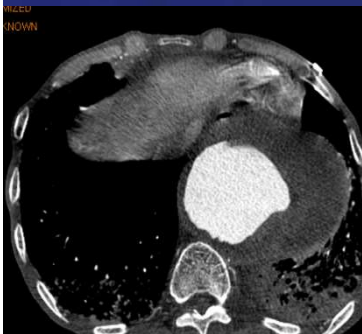

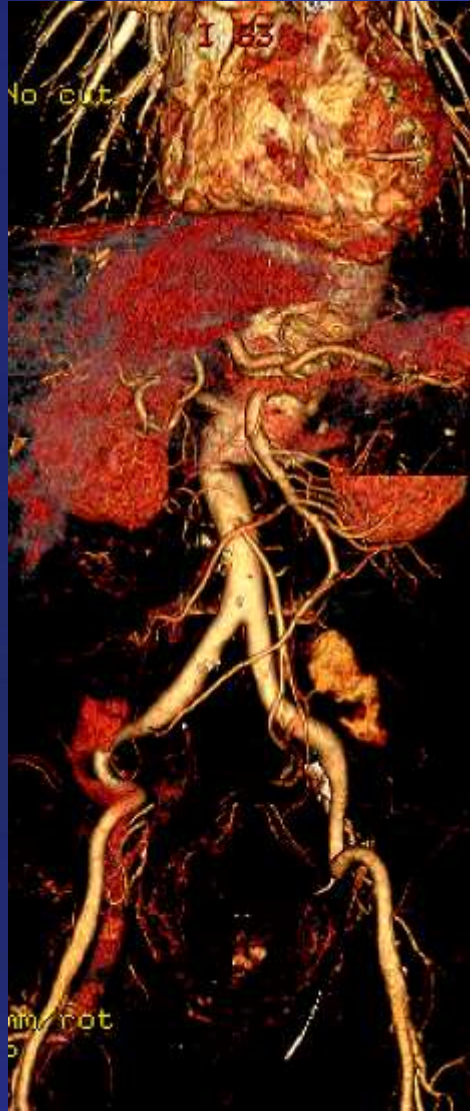

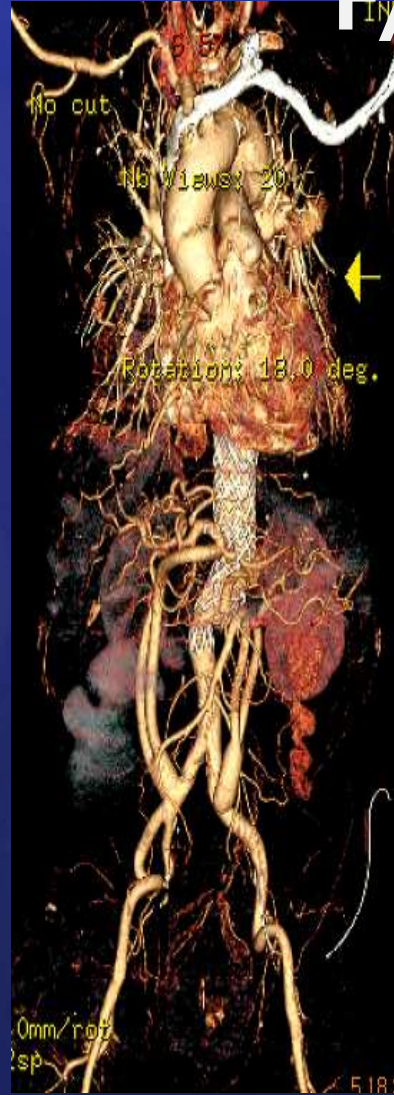

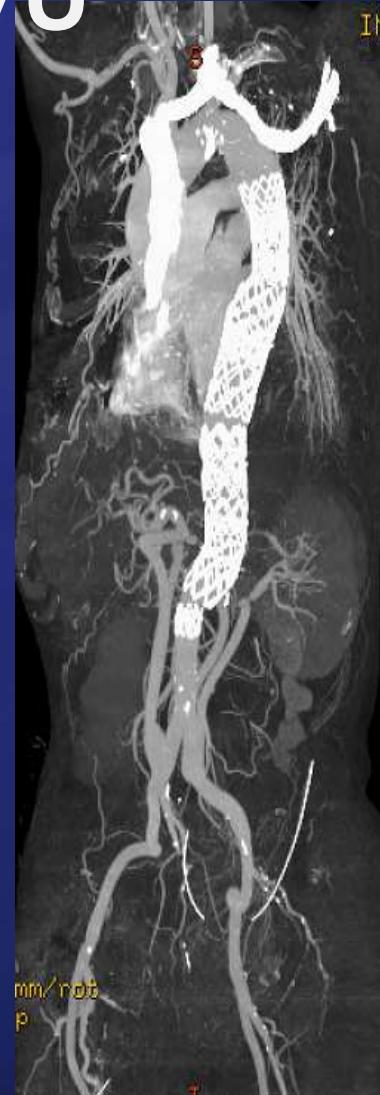

CASE REVIEW

SEAL Bifurcated Stent Graft

5 Years F/U



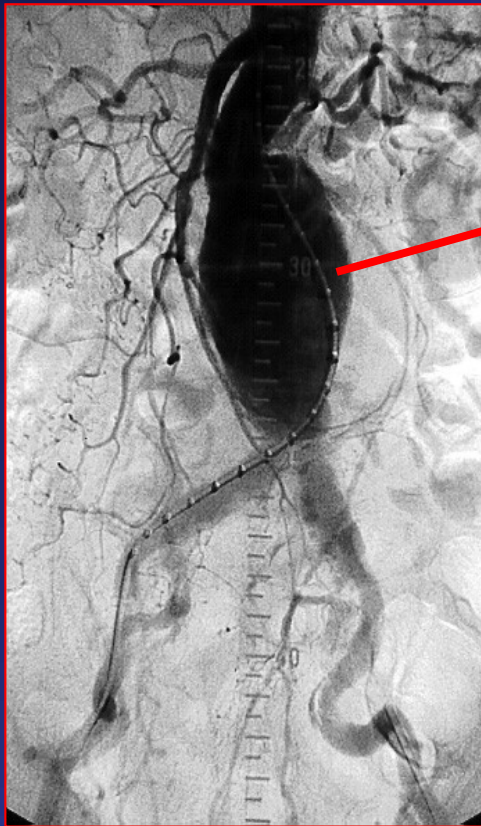

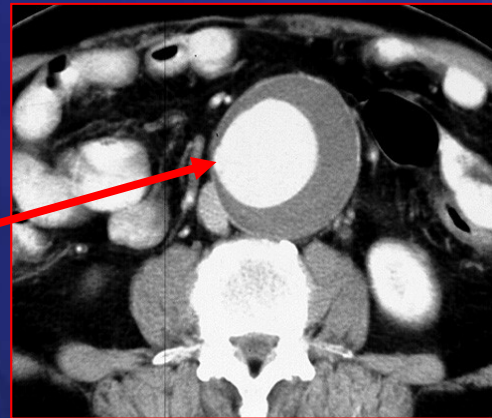

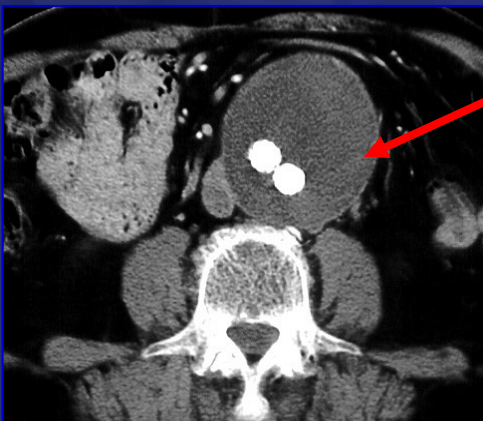

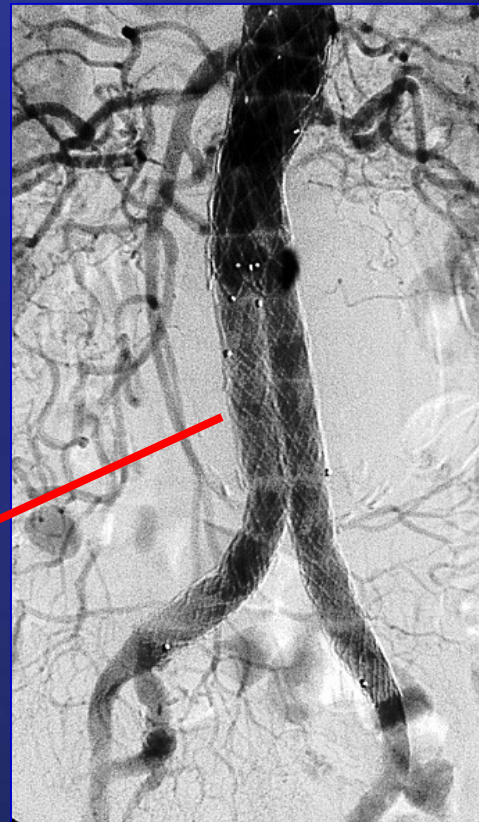

CASE REVIEW

SEAL Bifurcated Stent Graft



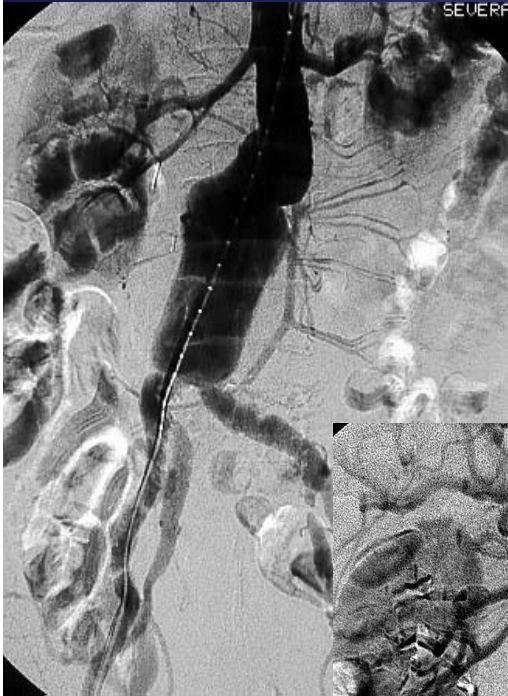

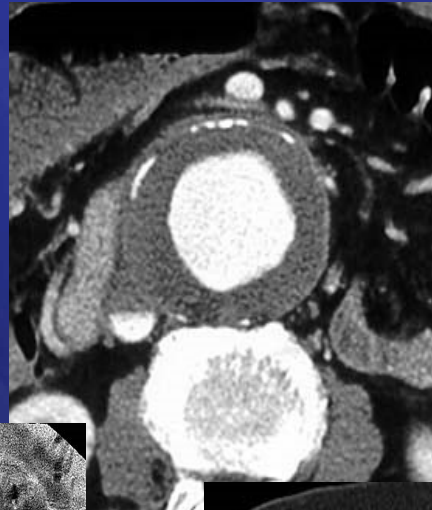

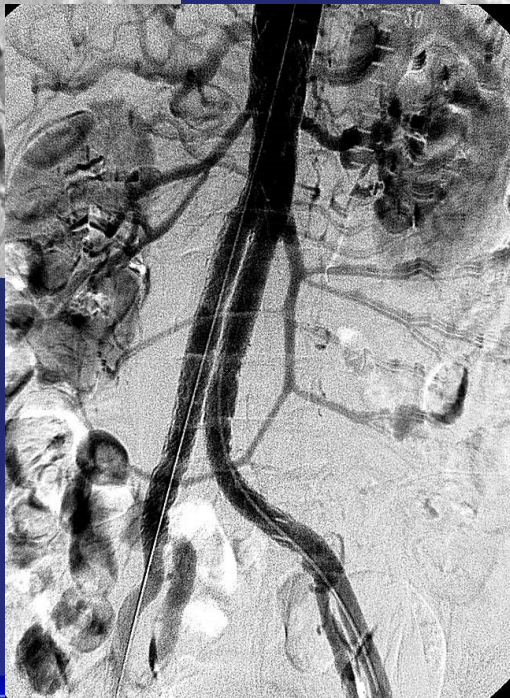

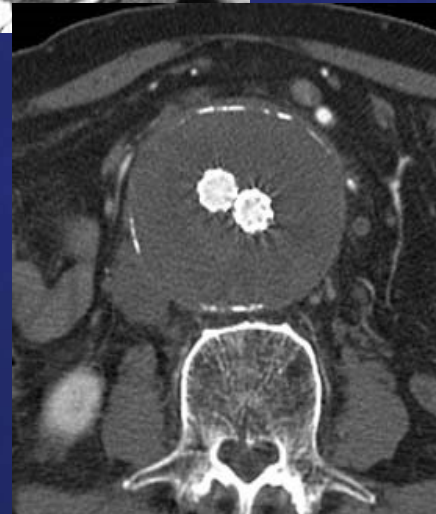

CASE REVIEW

SEAL Bifurcated Stent Graft

D ANGIO



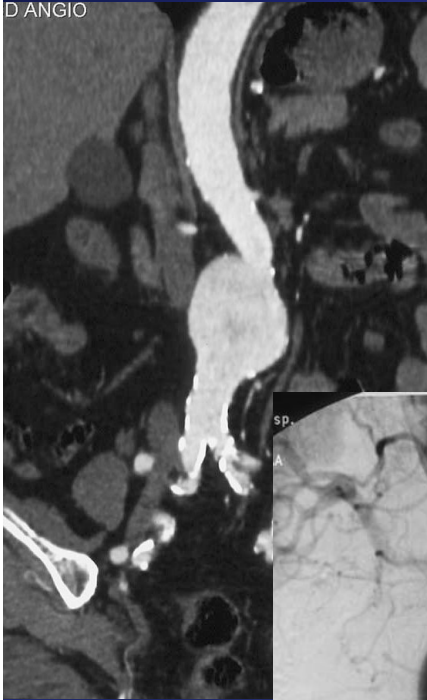

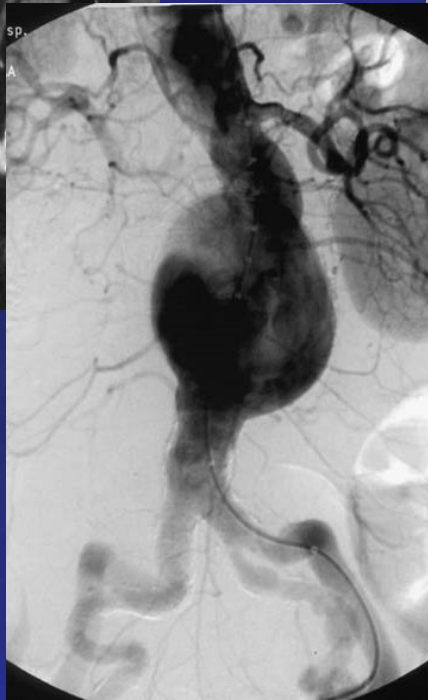

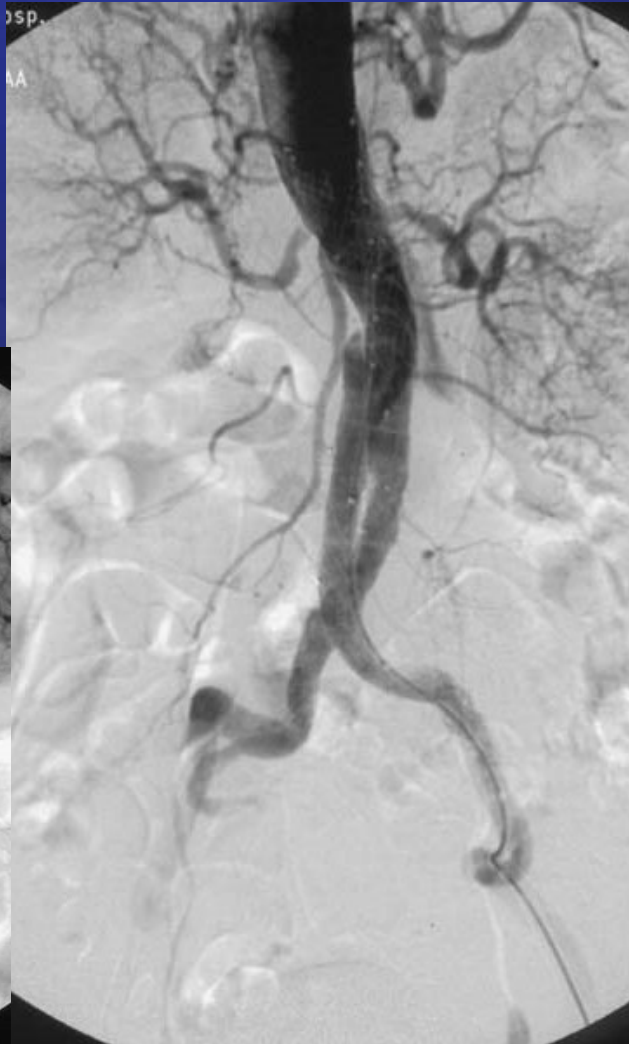

CASE REVIEW

SEAL Bifurcated Stent Graft



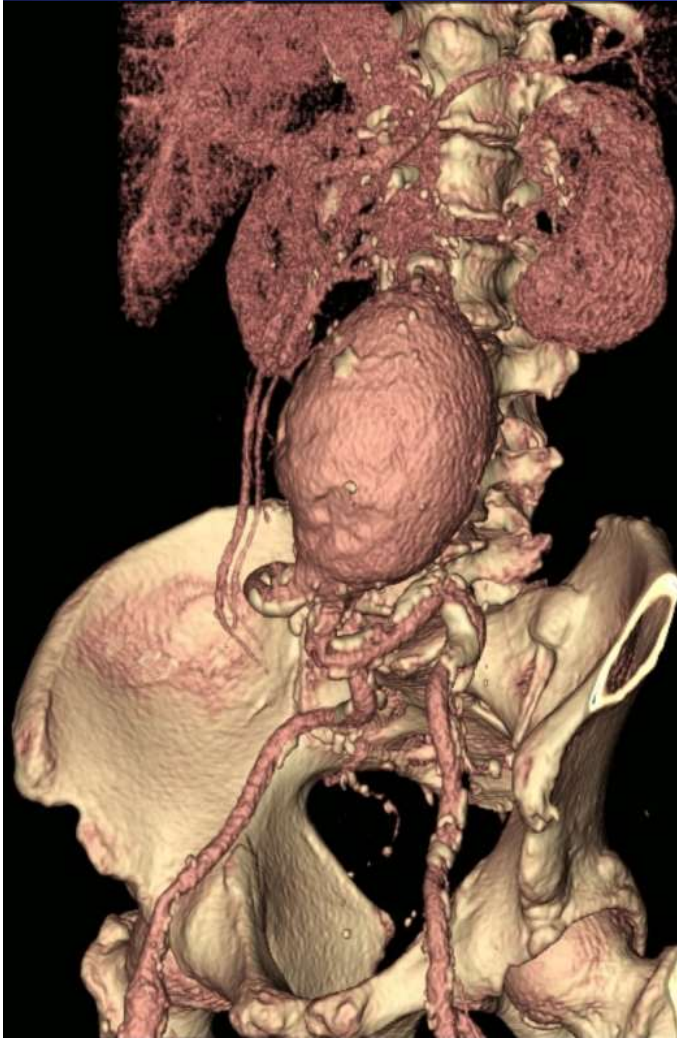

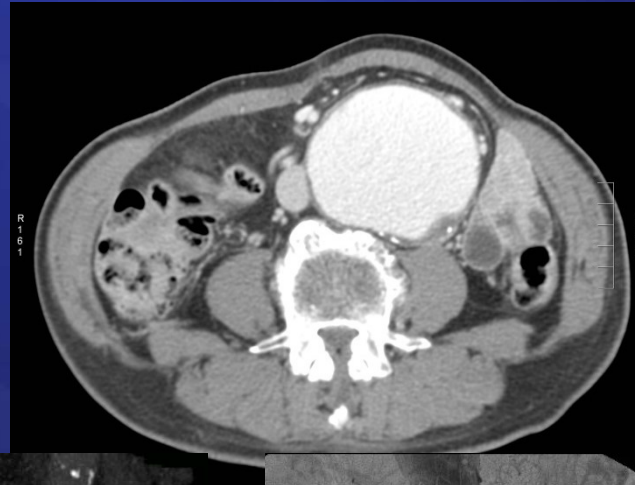

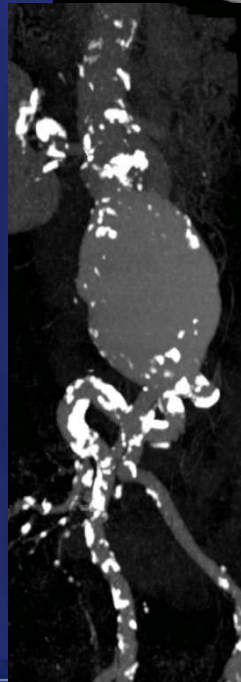

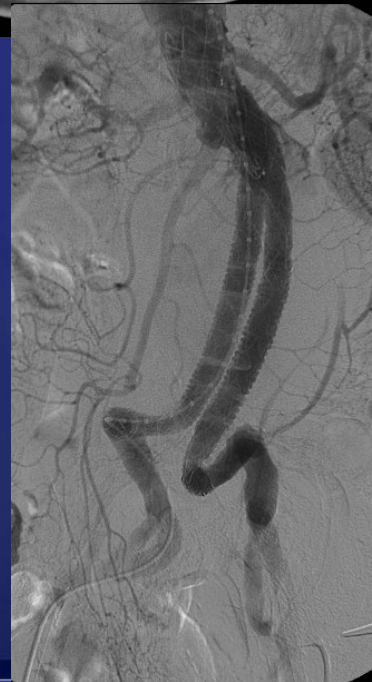



CASE REVIEW

SEAL Bifurcated Stent Graft



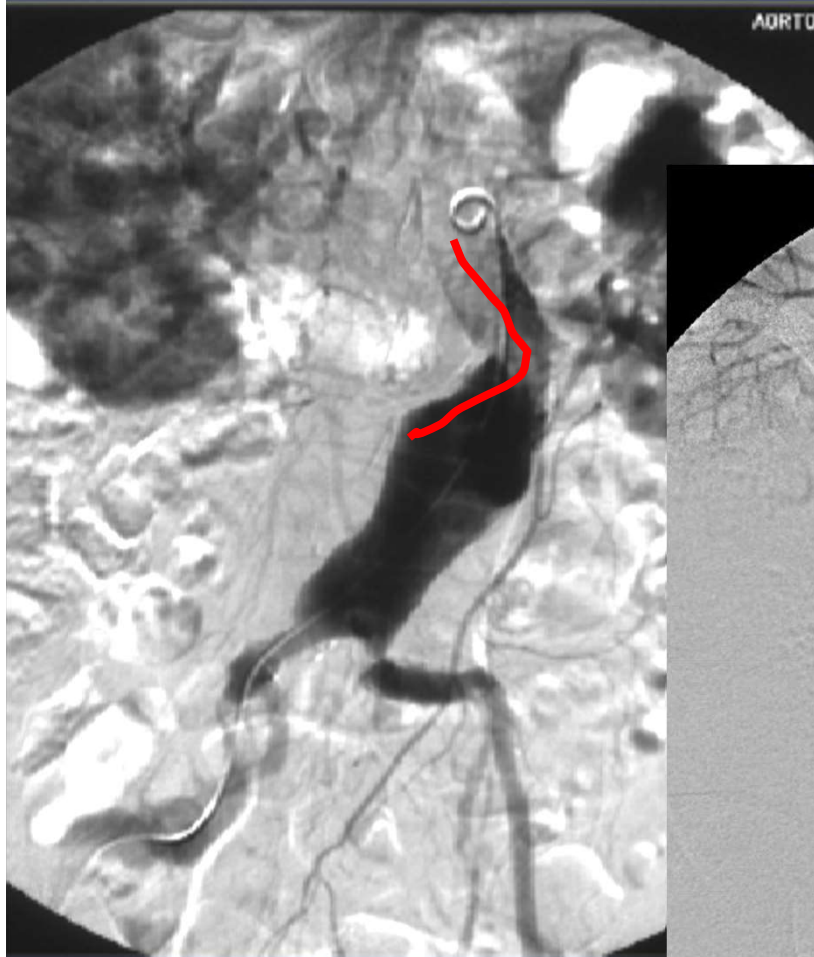

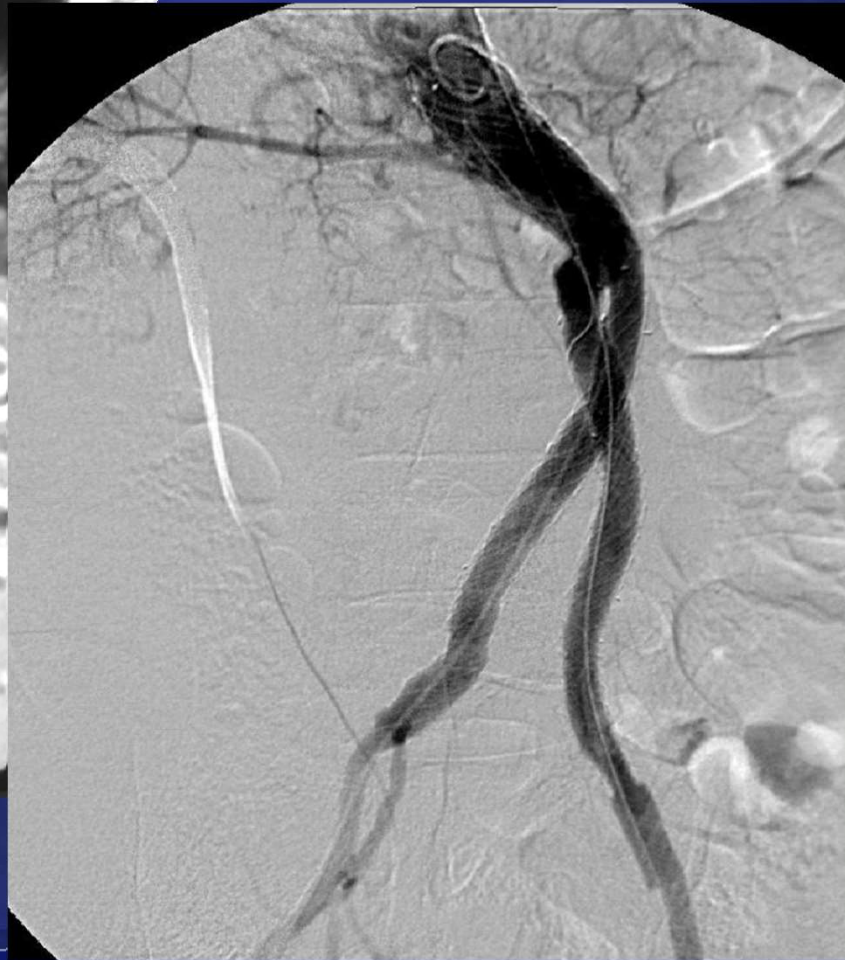

CASE REVIEW

SEAL Bifurcated Stent Graft



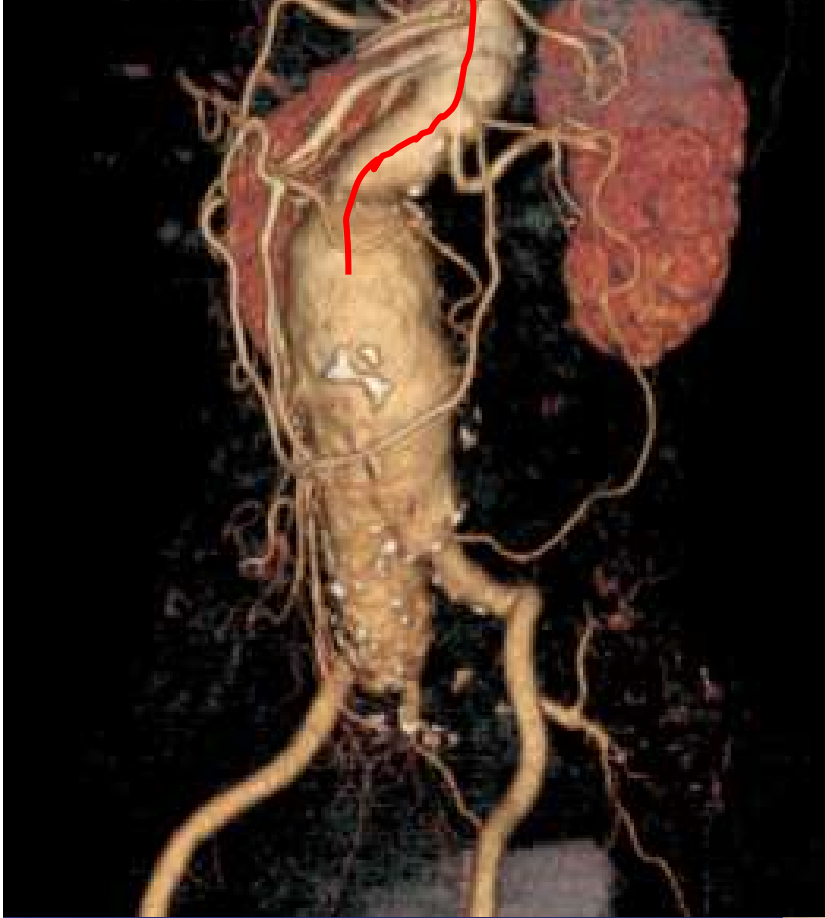

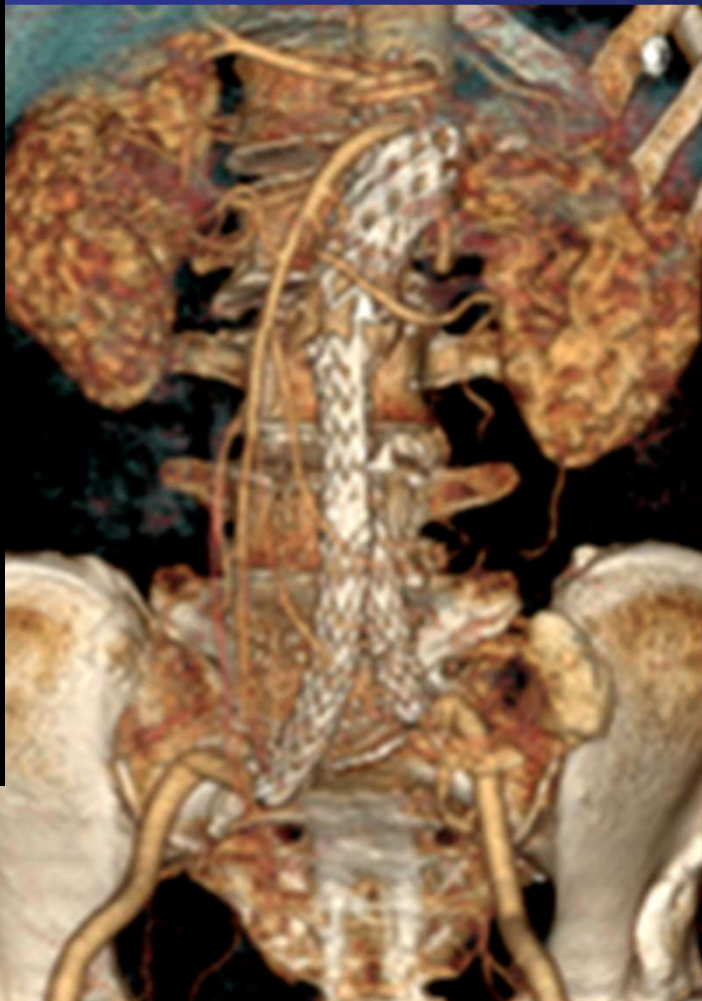

CASE REVIEW

SEAL Bifurcated Stent Graft



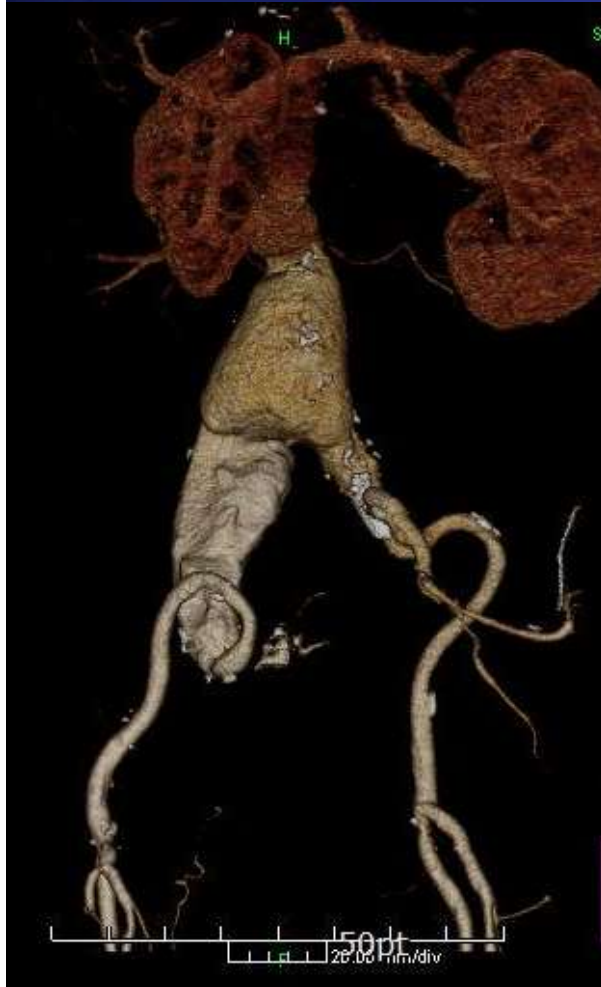

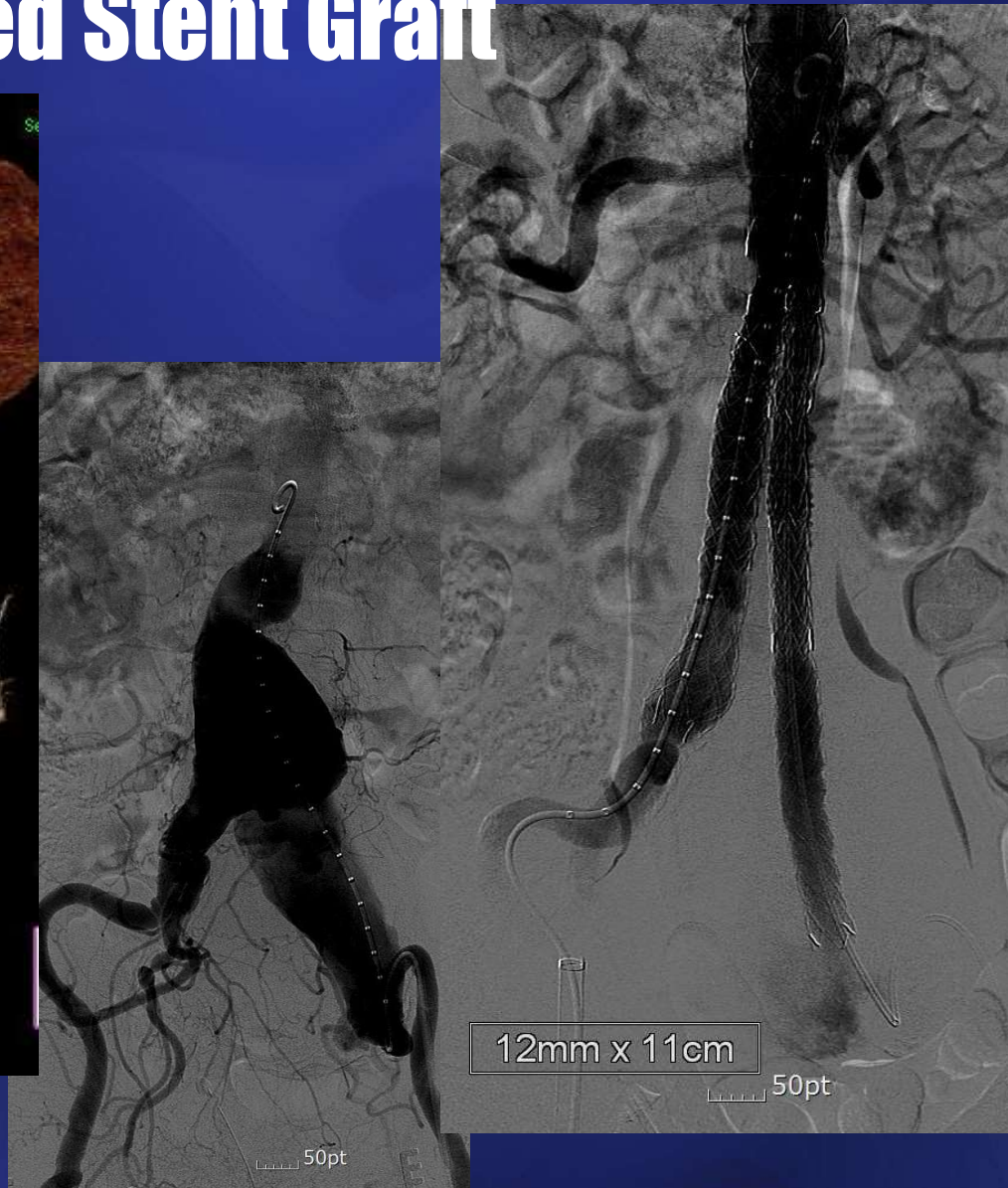

CASE REVIEW

SEAL Bifurcated Stent Graft



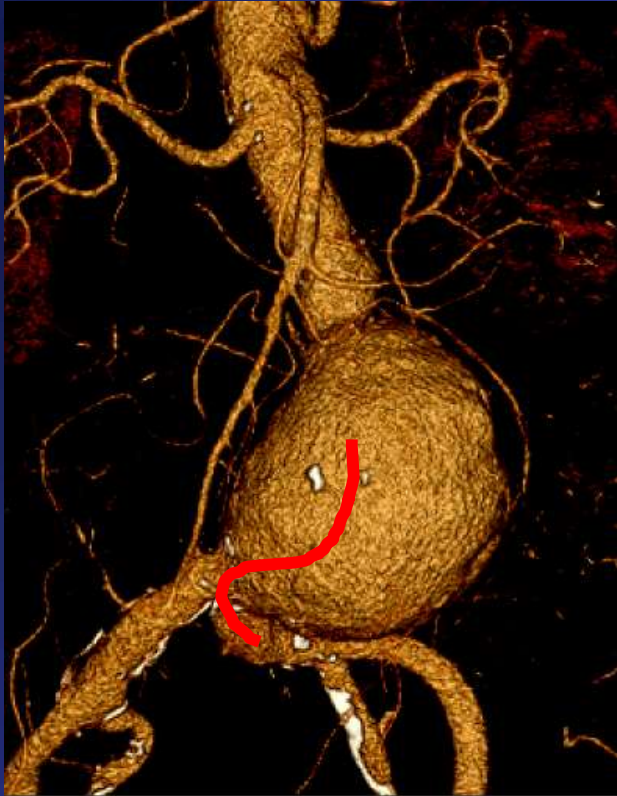

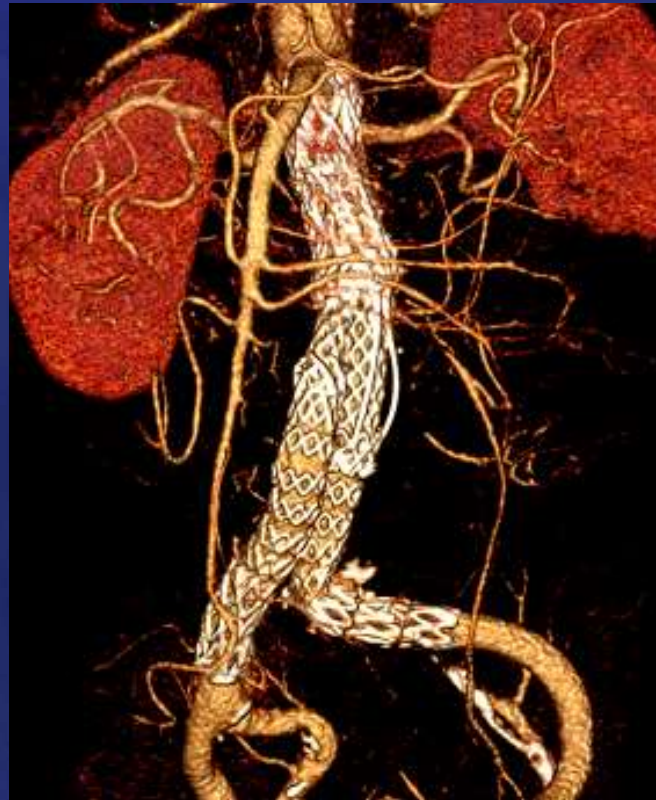

CASE REVIEW

SEAL Bifurcated Stent Graft



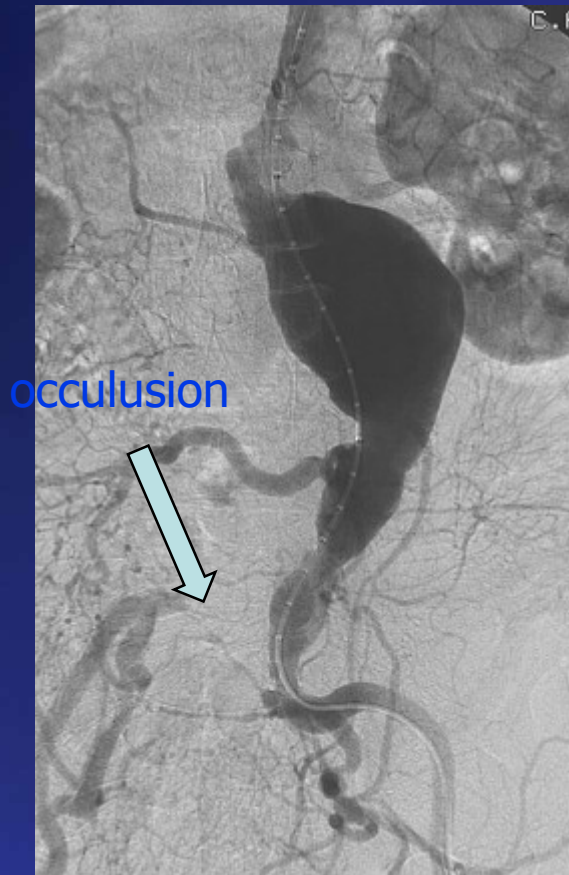

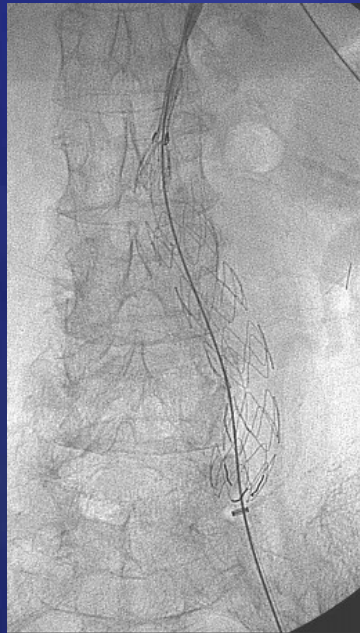

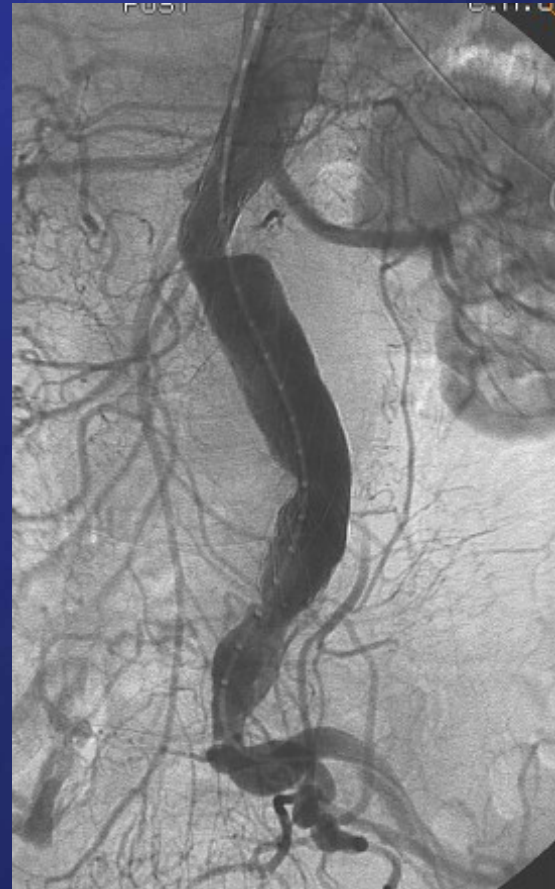

CASE REVIEW

SEAL Bifurcated Stent Graft

